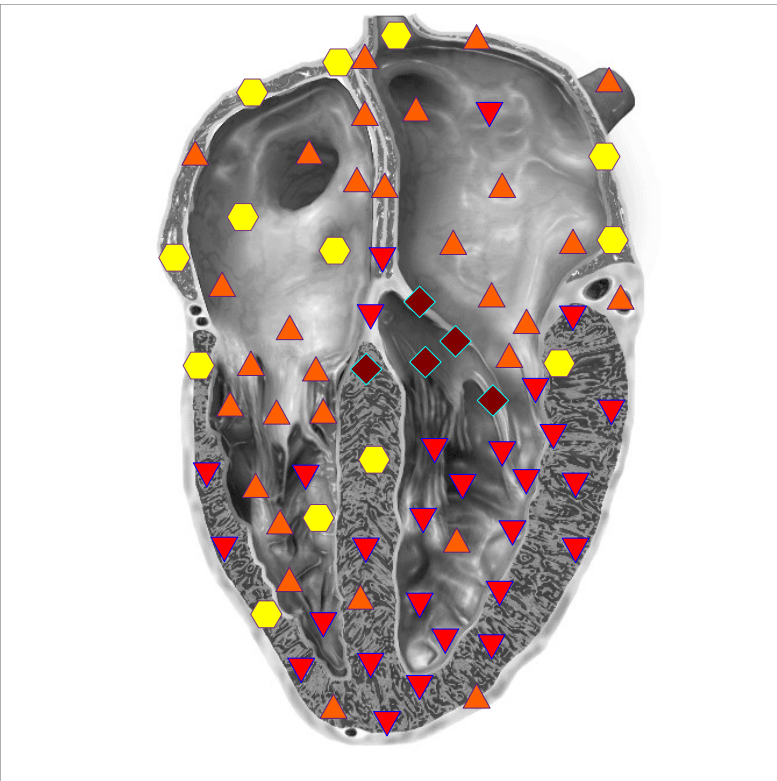
21.2.2026. LONGITUDINAL CROSS-SECTION OF HEART



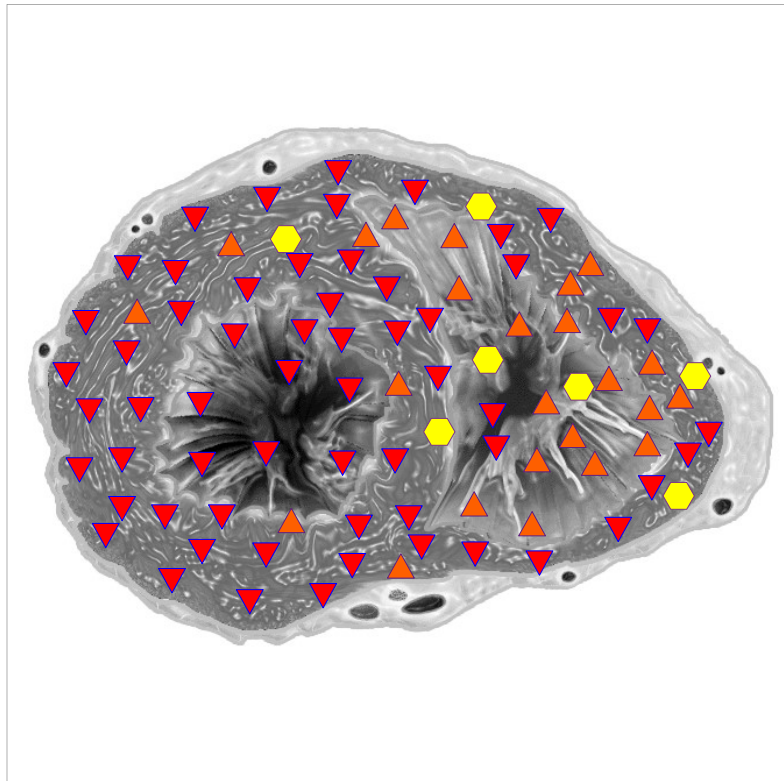

21.2.2026. TRANSVERSAL SECTION OF HEART

Sign: Doctor _____

